

# ARCHIVES

OF

# FAMILY MEDICINE

MARCH 1995



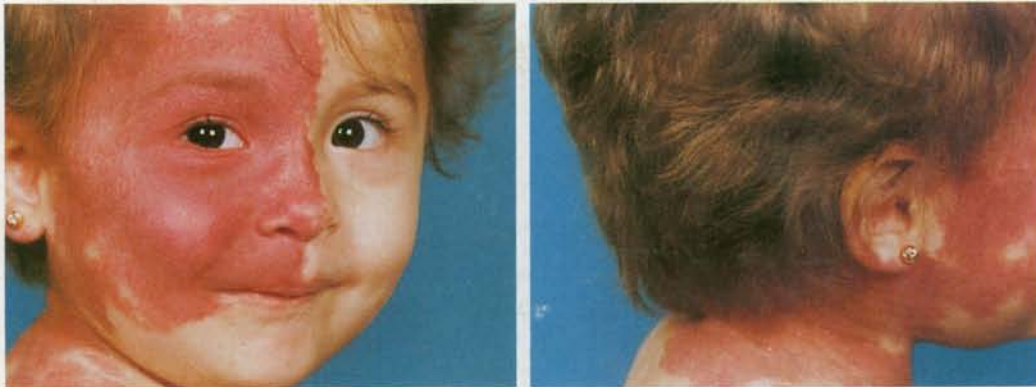

*An extensive port-wine stain involving most of the right side of the child's face. See page 201.*

---

DEVELOPMENT AND VALIDATION  
OF THE SDDS-PC SCREEN  
FOR MULTIPLE MENTAL DISORDERS  
IN PRIMARY CARE

---

USUAL CARE AND OUTCOMES  
IN PATIENTS WITH SINUS COMPLAINTS  
AND NORMAL RESULTS OF SINUS  
ROENTGENOGRAPHY

---

SEROPREVALENCE OF HERPES  
SIMPLEX VIRUS INFECTIONS  
IN A FAMILY MEDICINE CLINIC

---

PERCEIVED FAMILY STRESS AS A  
PREDICTOR OF HEALTH-RELATED  
OUTCOMES

---

DOES GRANDMA NEED CONDOMS?

---

SAFE DISCONTINUATION OF  
ANTIHYPERTENSIVE THERAPY

American Medical Association

Physicians dedicated to the health of America



PROPERTY OF  
ROBERT M. WHITE MEMORIAL  
LIBRARY  
PAOLI MEMORIAL HOSPITAL

122 LANCASTER PIKE  
MALVERN PA 19355-2123

