

ARCHIVES

OF

FAMILY MEDICINE

NOVEMBER 1994



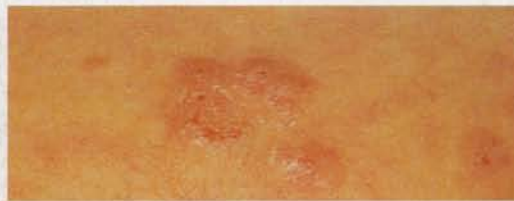

Chronic bullous disease of childhood can be confused with a number of common dermatologic conditions. See the Special Selection on page 1009.

THE PHYSICIAN'S ROLE: VIEWS OF THE PUBLIC AND THE PROFESSION ON SEVEN ASPECTS OF PATIENT CARE

C. A. McBride, D. A. Shugars, M. R. DiMatteo, H. S. Lepper, E. H. O'Neil, T. M. Damush

A CRITICAL REVIEW OF THE NEW ORAL CEPHALOSPORINS: CONSIDERATIONS AND PLACE IN THERAPY

D. P. Rodman, J. T. McKnight, R. L. Anderson

PATIENTS' INTERPRETATION OF QUALITATIVE PROBABILITY STATEMENTS

K. K. Woloshin, M. T. Ruffin IV, D. W. Gorenflo

COMMON HAND FRACTURES IN FAMILY PRACTICE

T. C. Schaffer

PSYLLIUM FOR THE REDUCTION OF CHOLESTYRAMINE-ASSOCIATED GASTROINTESTINAL SYMPTOMS IN THE TREATMENT OF PRIMARY HYPERCHOLESTEROLEMIA

J. J. Maciejko, R. Brazg, A. Shah, S. Patil, M. Rubenfire

HUMAN IMMUNODEFICIENCY VIRUS EARLY INTERVENTION PHYSICIAN GUIDELINES, SECOND EDITION

Advisory Group on HIV Early Intervention, Second Edition, American Medical Association

American Medical Association

Physicians dedicated to the health of America

